Contents

Preface	xi
Acknowledgments	1



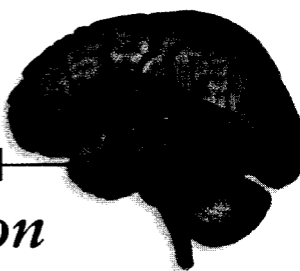

PART I

Introduction

Overview	4
The Nervous System	5
Cells	5
Gray Matter/White Matter	5
Connections	7
CNS/PNS	7
Constitution of the CNS	7
Principal Divisions of the Brain	8
Cranial Nerves and Spinal Segments	8
Cerebrospinal Fluid and Its Circulation	9
Cortical Areas	10
Using This Book	10
Terminology	10
Terms of Relation—The Special Case of the Human Head	12
Labels	12
Image Groups	14
Pathways	14
Navigation	14
Materials and Methods	14
Subjects	14
Brain Specimens	15
Radiological Imaging	16
References	17

The CNS and Its Blood Vessels



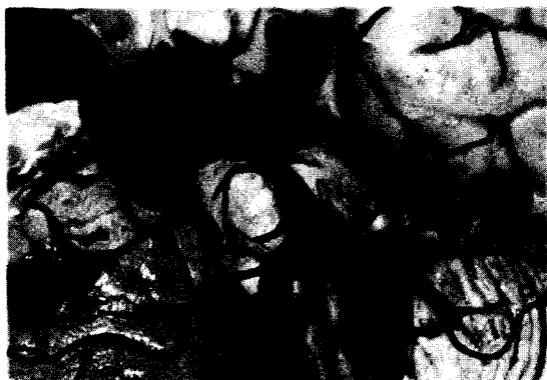

Brain	20
Cerebral Hemisphere and Brain Stem; Sulci and Gyri—Lateral Aspect	20
Cerebral Hemisphere and Brain Stem Arteries; Arteries of the Insula and Lateral Sulcus; Arterial Territories—Lateral Aspect	22
Cerebral Hemisphere and Brain Stem; Sulci and Gyri—Mesial Aspect	24
Cerebral Hemisphere and Brain Stem Arteries; Arterial Territories— Mesial Aspect.....	26
Cerebral Hemisphere and Brain Stem Arteries; by Conventional Angiography; by MRA— Lateral Projection	28
Dural Venous Sinuses and Folds (Diagrammatic); by Conventional Angiography; by MRV—Lateral Projection	30
Cerebral Hemispheres, Brain Stem and Arteries; by MRA—Anterior Aspect.....	32
Cerebral Hemisphere and Brain Stem Arteries and Veins by Conventional Angiography and Veins by MRV— Anteroposterior Projections	34

Cerebral Hemispheres and Brain Stem; Sulci and Gyri—Inferior Aspect	36
Cerebral Hemispheres and Brain Stem: Arteries and Cranial Nerves; Arterial Territories; Axial MRA—Inferior Aspect	38
Brain Stem	40
Brain Stem, Diencephalon, Basal Ganglia, and Cerebellum—Anterolateral Aspect	40
Brain Stem, Diencephalon, Basal Ganglia, and Cerebellum; Arteries and Cranial Nerves—Anterolateral Aspect	41
Brain Stem, Diencephalon, Basal Ganglia, and Cerebellum; Arterial Territories— Anterolateral Aspect	42
Brain Stem, Thalamus, and Striatum— Anterior Aspect	43
Brain Stem, Thalamus, and Striatum— Posterior Aspect	44
Brain Stem, Thalamus, and Striatum— Lateral Aspect	45
Cerebellum	46
Cerebellum—Superior Surface	46
Cerebellum—Inferior Surface	47
Spinal Cord	48
Arteries to Spinal Cord (Diagrammatic)	48
Segmental Arterial Supply of Spinal Cord (Diagrammatic)	49
Fiber Bundles	50
Principal Fiber Bundles in Cerebral Hemisphere and Brain Stem (Semi-Schematic)—Lateral and Mesial Aspects	50
Principal Fiber Bundles in Coronal, Axial, and Sagittal Brain Sections (Semi-Schematic)	51

Brain Slices



Coronal Sections	54
Coronal Section Through Rostral Wall of Lateral Ventricle with Vessel Territories.....	54
Coronal Section Through Anterior Limit of Putamen with MRI.....	56
Coronal Section Through Head of Caudate Nucleus and Putamen with MRI.....	58
Coronal Section Through Anterior Limit of Amygdala with Vessel Territories	60
Coronal Section Through Tuber Cinereum with MRI	62
Coronal Section Through Interventricular Foramen (Foramen of Monro) with Vessel Territories.....	64
Coronal Section Through Anterior Nucleus of Thalamus with MRI	66
Coronal Section Through Mamillothalamic Tract (Fasciculus) with Vessel Territories	68
Coronal Section Through Mamillary Bodies with MRI	70
Coronal Section Through Subthalamic Nucleus with Vessel Territories.....	72
Coronal Section Through Posterior Limit of Interpeduncular Fossa with MRI.....	74

Coronal Section Through Posterior Commissure with Vessel Territories	76
Coronal Section Through Commissure of Superior Colliculi with MRI.....	78
Coronal Section Through Quadrigeminal Plate with Vessel Territories	80
Coronal Section Through Fourth Ventricle (IV) with MRI.....	82
Coronal Section Through Posterior Limit of Hippocampus with Vessel Territories	84
Coronal Section Through Posterior Horns of Lateral Ventricles with MRI.....	86
Sagittal Sections.....	88
Sagittal Section Through Superior, Middle, and Inferior Temporal Gyri with Vessel Territories.....	88
Sagittal Section Through Insula with MRI	90
Sagittal Section Through Claustrum and Lateral Putamen with Vessel Territories.....	92
Sagittal Section Through Lateral Putamen with MRI	94
Sagittal Section Through Termination of Optic Tract with MRI.....	96
Sagittal Section Through Pulvinar with Vessel Territories.....	98
Sagittal Section Through Ambient Cistern with MRI.....	100
Sagittal Section Through Olfactory Tract with Vessel Territories.....	102
Sagittal Section Through Inferior Cerebellar Peduncle (Restiform Body) with Vessel Territories.....	104
Sagittal Section Through Superior Cerebellar Peduncle (Brachium Conjunctivum) with MRI	106
Sagittal Section Through Red Nucleus with Vessel Territories.....	108

Sagittal Section Through Cerebral
Aqueduct (Aqueduct of Sylvius) with MRI ... 110

Axial Sections 112

Axial Section Through Superior
Caudate Nucleus with MRI 112

Axial Section Through Inferior Corpus
Callosum with Vessel Territories 114

Axial Section Through Superior Putamen
with MRI 116

Axial Section Through Putamen with
Vessel Territories 118

Axial Section Through Frontoparietal
Opercula with MRI 120

Axial Section Through Midlevel
Diencephalon with Vessel Territories 122

Axial Section Through Anterior
Commissure with MRI 124

Axial Section Through Habenular
Commissure with Vessel Territories 126

Axial Section Through Superior
Colliculi with MRI 128

Axial Section Through Anterior
Perforated Substance with Vessel
Territories 130

Axial Section Through Inferior
Colliculi with MRI 132



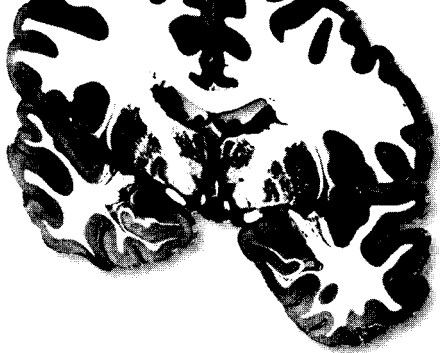

PART IV

Histological Sections

Cerebellum	136
Horizontal Section Through Fastigial Nucleus.....	136
Horizontal Section Through Dentate Nucleus	137
Brain Stem	138
Transverse Section Through Superior Colliculus with Vessel Territories	138
Transverse Section Through Oculomotor Nucleus	139
Transverse Section Through Inferior Colliculus with Vessel Territories	140
Transverse Section Through Superior Pons and Isthmus.....	141
Transverse Section Through Middle Pons with Vessel Territories.....	142
Transverse Section Through Facial Genu with MRI	143
Transverse Section Through Vestibulocochlear Nerve Root with Vessel Territories.....	144
Transverse Section Through Glossopharyngeal Nerve Root with Vessel Territories.....	145
Transverse Section Through Fourth Ventricle with Vessel Territories.....	146
Transverse Section Through Hypoglossal Nucleus with MRI	147
Transverse Section Through Inferior Olive with Vessel Territories.....	148
Transverse Section Through Decussation of Pyramids	149

Spinal Cord	150
Transverse Section Through Upper Cervical Level with Vessel Territories.....	150
Transverse Section Through Cervical Enlargement with MRI	151
Transverse Section Through Thoracic Level with Vessel Territories.....	152
Transverse Section Through Lumbar Enlargement with Vessel Territories.....	153
Transverse Section Through Sacral Level.....	154
Basal Ganglia and Thalamus	155
Coronal Section Through Nucleus Accumbens	155
Coronal Section Through Optic Chiasm.....	156
Coronal Section Through Anterior Commissure	157
Coronal Section Through Anterior Thalamic Tubercle.....	158
Coronal Section Through Mamillothalamic Tract	159
Coronal Section Through H Fields of <i>Forel</i> ..	160
Coronal Section Through Dorsal Lateral Geniculate Nucleus	161
Coronal Section Through Pulvinar	162
Hypothalamus	163
Coronal Section Through Optic Chiasm; Coronal Section Through Pituitary Stalk	163
Coronal Section Through Interthalamic Adhesion; Coronal Section Through Mamillary Bodies.....	164
Basal Forebrain	165
Coronal Section Through Olfactory Trigone and Nucleus Basalis	165
Hippocampus	166
Coronal Section Through Body of Hippocampus.....	166



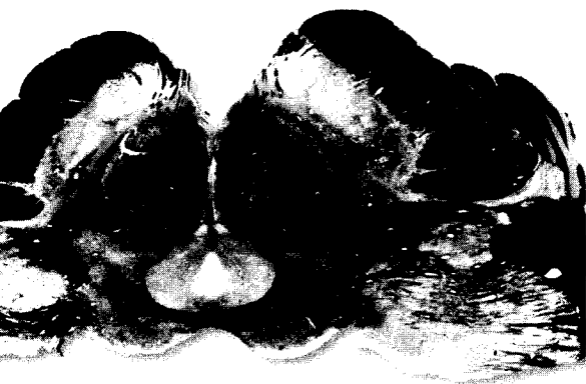

PART V

Pathways

Brain Stem	170
General Organization of Spinal Cord	
Gray Matter.....	170
General Organization of Cranial Nerve	
Gray Matter.....	172
Sensory Cranial Nerves and Nuclei	174
Motor Cranial Nerves and Nuclei.....	175
Organization of Cranial Nerve Nuclei into Columns—Posterior Aspect	176
Organization of Cranial Nerve Nuclei into Columns—Anterior Aspect.....	177
Thalamus	178
Hypothalamus	180
Sensory Systems	182
Touch and Position Sense Pathways: Posterior (Dorsal) Column/Medial Lemniscus and Trigeminal Main Sensory Nucleus.....	182
Touch Pathways: Anterior and Lateral Spinothalamic Tracts and Trigeminal Spinal Nucleus	184
Pain Pathways.....	186
Touch Pathways: Head and Face.....	188
Taste Pathways.....	190
Visual Pathways	192
Olfactory Pathways.....	194
Auditory Pathways.....	196

Sensory/Motor Systems	198
Vestibular Pathways	198
Motor Systems	200
Corticospinal (Pyramidal) and Corticobulbar Pathways.....	200
Rubrospinal and Tectospinal Pathways	202
Reticulospinal Pathways.....	204
Cerebellum	206
Cerebellar Pathways: Somatic Afferents	206
Cerebellar Pathways: Afferents (Non-Somatic).....	208
Cerebellar Pathways: Efferents	210
Basal Ganglia	212
Basal Ganglia Pathways	212
Arousal and Sleep	214
Arousal and Sleep Pathways.....	214
Hippocampus	216
Hippocampal Pathways: Afferents	216
Hippocampal Pathways: Efferents.....	218
Amygdala	220
Amygdalar Pathways: Afferents	220
Amygdalar Pathways: Efferents	222
Hypothalamus	224
Hypothalamic Pathways: Afferents.....	224
Hypothalamic Pathways: Efferents.....	226
Autonomic Systems	228
Autonomic Pathways: Afferents.....	228
Autonomic Pathways: Sympathetic Efferents.....	230
Autonomic Pathways: Parasympathetic Efferents.....	232
Modulatory Systems	234
Cholinergic and Dopaminergic Pathways	234
Noradrenergic and Serotonergic Pathways.....	236
Index	239